Issels Immuno-Oncology

Recurring Mediastinal Cancer

Complete Long Term Remission of Recurring Mediastinal Cancer throught the Issels Treatment in Combination with Two Single Doses of Chemotherapy

Patient K.W., Born 1926, file No. 600/6932 years cancer free and fully fit for work.TREATMENT HISTORYFirst Diagnosis | Standard Treatment | Issels Treatment

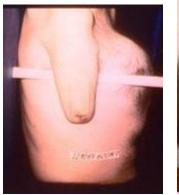

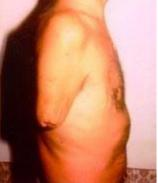

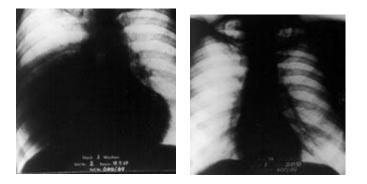

(Left) Before Issels Treatment; (Right) 1 year later. Patient is 32 years cancer free.

First Diagnosis

<u>1964</u>

Histology, Prosektur Klagenfurt: Solid malignant neoplasia of epithelial or mesenchymal genesis.

Issels Immuno-Oncology

Standard / Conventional Treatment

<u>November 1964</u> Surgery

November to December 1964 Radiation and chemotherapy.

<u>1968</u> Recurrence.

March 1969 2 single doses of chemotherapy. **No remission, but progression.**

Issels Treatment

<u>August 1969</u> Admission to Dr. Issels' hospital.

15 cm high and 27,5 cm wide protrusion of the anterior chest wall.

Soccerball sized shadow of the right lung.

<u>August to December 1969</u> 15 weeks of Issels Treatment (comprehensive immunotherapy) with two single high doses of Endoxana.

<u>November 1969</u> Beginning remission.

<u>April 1970</u> **Complete Remission.**

Follow-up until 1971

32 years cancer free and fully fit for work.

Issels Immuno-Oncology

DISCLAIMER: No claim is made that patients with similar diagnosis and/or treatment(s) will respond to the same extent as the patients shown. All testimonials have been provided voluntarily to share a patient's experience with the Issels Treatment and their state of health at the time. Some patients may have passed away due to age or disease. None of these patients received compensation or are related to the Issels Treatment Centers.