

# Issels Immuno-Oncology

## Primary Thyroid Cancer

Complete Long Term Remission Of A Primary Thyroid Cancer Achieved Through The Issels Treatment – Patient Refused Standard Treatment

**Patient G.K., Born in 1891, file No. 98/56**

**15 years cancer free, patient leading normal healthy life.**

TREATMENT HISTORY [First Diagnosis](#) | [Issels Treatment](#)



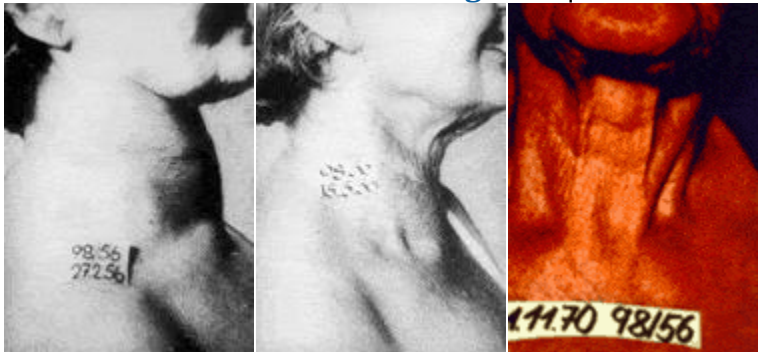

### First Diagnosis

1956

Histology, University of Berlin: Malignant struma with high degree of malignancy (Thyroid cancer).

**Patient refused all Standard Treatment.**

### Issels Treatment

February 1956

**Admission to Dr. Issels' hospital with untreated primary cancer and walnut size lymphnode behind left angle of mandible.**

14 weeks of Issels Treatment (comprehensive immunotherapy).

**Complete Remission of cancer.**

### Follow-up until 1971

**Reveals no recurrence.**

**15 years cancer free, patient leading normal healthy life.**

# Issels Immuno-Oncology

DISCLAIMER: No claim is made that patients with similar diagnosis and/or treatment(s) will respond to the same extent as the patients shown. All testimonials have been provided voluntarily to share a patient's experience with the Issels Treatment and their state of health at the time. Some patients may have passed away due to age or disease. None of these patients received compensation or are related to the Issels Treatment Centers.